## RESEARCH Open Access



# Markers in blood and saliva for prediction of orthodontically induced inflammatory root resorption: a retrospective case controlled-study

Dilara Yashin<sup>1</sup>, Oyku Dalci<sup>1</sup>, Mohammed Almuzian<sup>1,3,4\*</sup>, Jenkin Chiu<sup>1</sup>, Rajiv Ahuja<sup>1</sup>, Apurv Goel<sup>2</sup> and M. Ali. Darendeliler<sup>1</sup>

### **Abstract**

**Background:** Hormonal and enzymatic factors may render certain individuals more susceptible to orthodontically induced inflammatory root resorption (OIIRR). The objectives of this study are (1) to identify biochemical key markers in blood and saliva that may be correlated to the trend of extensive OIIRR and (2) to utilise these markers to predict a susceptible patient-receiving orthodontic treatment.

**Methods:** Nine patients (mean age 23 + 2.9 years) who had moderate to severe OIIRR that assessed via orthopantomograms and met the inclusion criteria were classified as the root resorption group (RRG). Blood chemistry was evaluated using the collection of fasting blood and unstimulated saliva samples. Multiplex enzyme-linked immunosorbent assay (ELISA) arrays were used to screen blood and saliva samples for human cytokines, chemokines and several key enzymes that may play a role in root resorption following orthodontic force application. Biochemical findings from 16 matching subjects were used as the control (CG) for comparative measurements.

**Results:** Patients with moderate to severe OIIRR showed a significant increase in salivary cytokines including interleukin (IL) 7, IL-10, IL-12p70 and interferon-gamma (IFN- $\gamma$ ) level as well as a significant decrease in IL-4 level. Osteocalcin and procollagen type I N-terminal peptide (P1NP) appeared to be the only blood factors that showed a significant difference, more in the CG than the RRG.

**Conclusions:** Saliva might be a more valuable way of measuring changes in cytokine expression than blood secondary to orthodontic treatment. Although the increased expression of pro-inflammatory and anti-inflammatory cytokines may be determinants in the development of moderate to severe OIIRR, cytokine expression may be affected by several potential inflammations in another part of the body. Future research could investigate the cause/effect relationship of different cytokines, in a larger group of patients and at different time intervals, using digital subtraction radiography techniques and microfluidic biosensors.

### **Background**

Orthodontically induced inflammatory root resorption (OIIRR) is not an uncommon introgenic consequence of orthodontic treatment [1]. The inflammatory component of OIIRR comes from force application inducing local

biological changes that are essential for tooth movement and also the cause of root resorption process [2]. While in most patients the degree of root resorption is minor and barely noticeable, moderate to severe resorption can be exhibited in several teeth, especially in the aesthetic zone [3]. In their 1988 paper, Lavender and Malmgren quantified root resorption with an index in which grade 1 is an irregular root contour; grade 2 is apical root resorption of less than 2 mm; grade 3 is apical root resorption greater than 2 mm to one third of the original

Full list of author information is available at the end of the article



<sup>\*</sup> Correspondence: dr\_muzian@hotmail.com

<sup>&</sup>lt;sup>1</sup>Discipline of Orthodontics, Faculty of Dentistry, University of Sydney, Sydney, Australia <sup>3</sup>John Radcliffe Hospital, Oxford University Hospitals NHS Foundation Trust, Oxford, LIK

root length; and grade 4 is root resorption exceeding one third of the original root length [4].

There are limitations in finding clinical markers (factors) of root resorption during active orthodontic treatment. Although the anatomical risk factors have been investigated extensively [5–7], they account for only 20–30% of the expected variation in severity of OIIRR, indicating that they are not definitive predictors [5]. Some studies indicated that progress radiographs, taken at 6 to 12 months into treatment, could detect early OIIRR [7]. However, there is difficulty in using conventional radiography in detecting early levels of root demineralisation [8] because it takes approximately 30–60% of mineral content loss in order to visualise changes radiographically [8, 9]. Hence, conventional radiography should be used as an aid for comparison of treatment outcome as opposed to clinical markers for monitoring early changes in OIIRR.

Orthodontic movement is a micro-trauma to the periodontal ligament associated with a cascade of local periodontal inflammatory cycle [10]. Secondary to orthodontic movement, several local anti-resorptive and pro-resorptive cytokines have been observed [11-13]. Pro-resorptive cytokines such as interleukin (IL)-1 family (i.e. IL-1 $\beta$ ), IL-6, IL-7, IL-8 and TNF- $\alpha$ . IL-1 $\beta$  which directly induce osteoclastogenesis and promote osteoclast function [14, 15]. Similarly, IL-6 acts synergistically with IL-1 and TNF-α on osteoclastogenesis and promotes osteoclast function [14, 15]. IL-7 works indirectly through the induction of TNF- $\alpha$ , an important augmenter of receptor activator of nuclear factor kappa-B ligand (RANKL) mediated osteoclastogenesis [16] while IL-8 enhances RANKL expression [17], both increase osteoclast generation and activates osteoclasts. On the other hand, the anti-resorptive cytokine such as IL-4 and interferon-gamma (IFN-γ) suppresses osteoclastogenesis and T-cell of RANKLinduced osteoclastogenesis, respectively [18, 19]. Granulocyte macrophage colony-stimulating factor (GM-CSF) is another anti-resorptive cytokine that inhibits bone resorption along with IL-4, IL-10, IL-13, IL-18 and IFN-γ [20].

There are several systemic biomarkers that could be related to OIIRR. For instance, the relationship between OIIRR and thyroxine hormone is still controversial; however it was found that the level of alkaline phosphatase rises significantly in patients with OIIRR [21]. Calcitonin has been proven to reduce orthodontic movement and thus may also affect root resorption [22]. On the other hand, an animal study showed that administration of osteocalcin could accelerate movement and subsequently might induce severe OIIRR [23]. Parathyroid hormone (PTH) acts synchronisingly with calcitonin to control the level of calcium in bone. Increased level of PTH is associated with skeletal calcium deficiency, faster tooth movement and may be increased OIIRR [24, 25]. There is also some

evidence indicating that T-lymphocytes are contributor to the inflammatory response secondary to orthodontic force, OIIRR and bone remodelling [26]. Brezniak et al. stated that consumption of alcohol during orthodontic treatment is related to high risk of OIIRR due to vitamin D hydroxylation in the liver [27]. Similarly, Collins and Sinclair showed that the number of mononuclear osteoclasts boosted following administration of vitamin D in the periodontal ligament of rats; this was associated with faster tooth movement and may be related to higher OIIRR [28]. The elevated level of IgE in patients with an allergy has association, but not statistically significant, with an increased risk of OIIRR [29].

The primary aim of this pilot study is to identify key local, in saliva, and systemic, in blood, biological markers that are associated with OIIRR in patients with moderate to severe root resorption. Secondly, this paper aims to use these findings to develop a predictive model for identifying patients susceptible to extensive OIIRR in order to allow for primary prevention of this serious complication. The null hypothesis of this project stated that there are no correlations between biological markers found in blood or saliva and the severity of OIIRR.

### Methods

### Sample

This is a single centre study approved by the Ethics Review Committee of the Sydney Local Health District (Protocol No X11-0028). All participants who had had their treatment completed between 2010 and 2012 at the Orthodontic Department of Sydney Dental Hospital (SDH) had been screened. Thirty-five participants had been identified of having moderate to severe root resorption (Grades 3 and 4) of at least three or more teeth at the completion of their treatment. The diagnostic criteria by Levander and Malmgren were used for assessing the severity of OIIRR seen in digital and non-digital orthopantomograms (OPGs).

The 35 identified participants were re-evaluated against specific inclusion and exclusion criteria. The inclusion criteria involved participants who were (a) willing to participate in the research; (b) finished their orthodontic treatment within 2 years and not receiving any active orthodontic treatment at the time of study and (c) the duration of their previous active orthodontic treatment should be less than 24. Participants with (a) active systemic disease; (b) history of allergy; (c) history of dental injury including but not limited to endodontic, periodontal, and physical; (d) morphological variation of resorbed teeth at the start of treatment; and (e) recent oral infections within 1 month such as flu, colds, herpes zoster and other oral ulcerations were excluded. The justification for this strict criteria was based on the fact that literature had shown that oral infection and dental trauma, and orthodontic treatment at the time of sample collection, could alter cytokine expression and induce root resorption not only to the individual tooth but surrounding teeth [3]. Following the application of these criteria, 25 participants had been excluded. Henceforth, only nine participants (mean age of  $23 \pm 2.9$  years) remained, namely root resorption group (RRG). Three subjects of the RRG had moderate OIIRR and the remaining had severe OIIRR, the RRG consisted of six females (mean age  $22 \pm 2.2$  years) and three males (mean age 25 + 3.6 years). Data from 16 participants, who met the previously mentioned inclusion/exclusion criteria and had not developed significant OIIRR, were used as a control (CG) (Fig. 1).

### Assessment of OIIRR

Although a periapical radiograph is considered the gold standard for assessment of OIIRR, as this study was retrospective in nature, OPGs were available and hence used in this study. The degree of OIIRR was assessed from the OPG using the equation (Fig. 2) as proposed by Linge and Linge in 1991 [30]:

$$OIIRR = (r1 - r2) * (C1/C2)$$

Magnification error (C1/C2) developed using the ratio of the pre- (C1) and post-treatment (C2) radiographical crown height. The non-adjusted degree of OIIRR (r1-r2) was calculated as the difference between pre-treatment (r1) and post-treatment (r2) radiographical root length.

### Blood and saliva sample collection and analysis

Fasting for 12 h before blood and saliva collection had been requested from participants. Blood chemistry had been assessed through the collection of 33 mL of fasting blood by a phlebotomist at Douglass Hanly Moir Pathology (DHM) in St Vincent's Clinic. Participants were also asked to brush their teeth in the clinic without toothpaste and to rinse with de-ionised water prior to collection of 10 mL of unstimulated saliva by expectoration into polypropylene tubes with protease inhibitors.

Blood and saliva samples were stored in a -80 °C freezer until transported to Australian Proteome Analysis Facility (APAF) at Macquarie University for analysis. Multiplex enzyme-linked immunosorbent assays

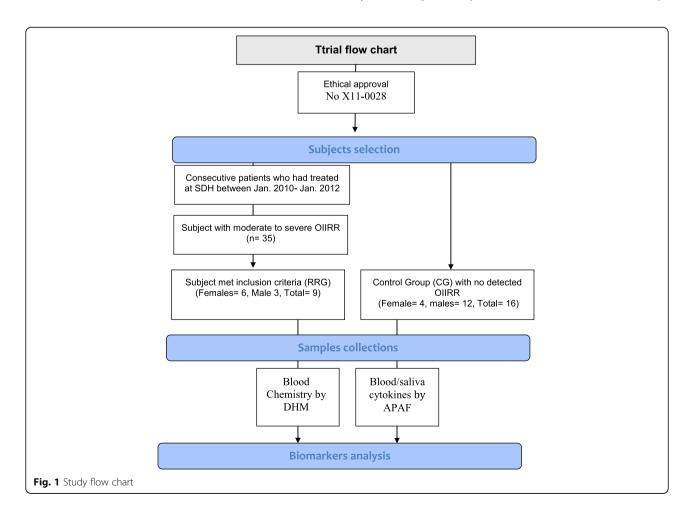

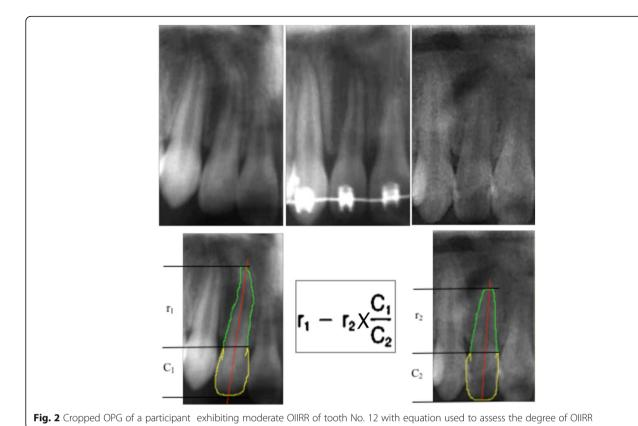

**Table 1** Biomarkers tested in patients with moderate to severe OIIRR

Omn	
Blood chemistry	Blood and saliva—human high sensitivity cytokines/chemokines
Alkaline phosphate (ALP)	Granulocyte macrophage colony- stimulating factor (GM-CSF)
Calcitonin	Interferon-gamma (IFN-γ)
Calcium	Interleukin 1-beta (IL-1β)
Erythrocyte sedimentation rate (ESR)	Interleukin-10 (IL-10)
Full blood count (FBC)	Interleukin-12p70 (IL-12 p70)
IgE	Interleukin-13 (IL-13)
Osteocalcin	Interleukin-2 (IL-2)
Parathyroid hormone (PTH)	Interleukin-4 (IL-4)
Procollagen type I N-terminal peptide (P1NP)	Interleukin-5 (IL-5)
T-lymphocytes	Interleukin-6 (IL-6)
Thyroxine (Free T4)	Interleukin-7 (IL-7)
Vitamin 1,25-D (Vit-D)	Interleukin-8 (IL-8)
	Tumour necrosis factor-alpha (TNF- $\alpha$ )

(ELISA) was used to screen the samples' saliva for cytokines, chemokines and several key enzymes that may play a role in OIIRR. Blood chemistry results were obtained from DHM pathology and analysed at APAF for significance. Table 1 shows blood chemistry factors and blood/saliva cytokines that were analysed by DHM and APAF individually.

### Statistical analysis

### Cytokine expression analysis

Fluorescence intensity (FI) was used as the outcome measure for the concentration of cytokine expression in CG and RRG. Boxplots plotting FI versus cytokine expression for each diagnosis group allowed for a visual indication of data distribution and trends. A two-way analysis of variation (ANOVA) was conducted to investigate the effect of diagnosis on fluorescence through the use of the following mixed model calculation:

$$Log(F1)$$
~Diagnosis\*Cytokine+Sample+Gender  $+(1|Age)+(1|Patient)+(1|Generalised\ Ethnicity)$ 

This accounts for the random effects of patients, age and ethnicity, and the fixed effects of diagnosis, sample, gender and cytokines. Besides, a one-way ANOVA was conducted to investigate the effect of diagnosis on blood and saliva cytokine. All statistical analysis was conducted using R Statistical Software (Foundation for Statistical Computing, Vienna, Austria) and the statistical significance was set at the p < 0.05 level.

### **Blood chemistry analysis**

Chi-square tests were conducted to clarify the association of blood proteins' levels and diagnosis. Both CG and RRG groups had been subclassified into three categories: increased, decreased and no difference group, according to the level of the significantly changed blood proteins.

### **Results**

### Cytokine expression

Cytokine expression, as expressed by FI values, revealed significant findings in saliva samples of RRG patients. There was a statistically significant decrease in cytokine expression of IL-4 (p = 0.05) and a significant increase in cytokine expression of IFN- $\gamma$  (p = 0.01), IL-10 (p = 0.03), IL-12p70 (p = 0.02), and IL-7 (p = 0.0001) in RRG compared to CG (Fig. 3a). However, there was no significant difference between moderate and severe RRG itself (Fig. 3b).

Figure 4 showed that cytokine expression from blood samples according to RRG versus CG revealed no significant difference (p > 0.05). Likewise, there was no significant difference in cytokine expression between male and female subjects (p > 0.05).

### **Blood chemistry**

Blood chemistry results showed normal level for all proteins factors in both CG and RRG, except for osteocalcin (p = 0.039) and procollagen Type I N-Terminal Peptide (P1NP) (p = 0.033) concentrations. The proportion of participant who showed an increased osteocalcin concentration was almost six times more in CG (62.5%) than RRG (11.1%). The proportion of participants who presented with an elevated P1NP concentration was higher in CG (75%) than those in RRG (22.2%). None of the participants in both groups had experienced a drop in P1NP and osteocalcin concentration. Furthermore, blood chemistry's trend tended to fit more closely with gender than with diagnosis; osteocalcin and P1NP levels were significantly elevated in male's subgroup of the controlled sample compared to the counterpart (p < 0.05). On the other hand, there was no significant gender difference in

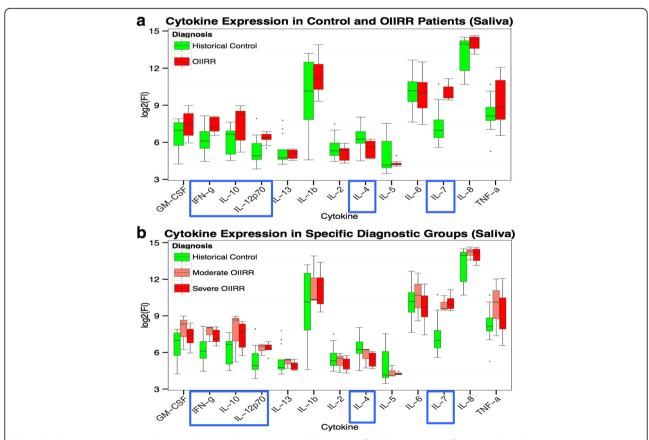

**Fig. 3** Cytokine expressions in saliva samples according to (**a**) general diagnosis of OIIRR comprising of severe and moderate root resorption groups compared to CG and (**b**) specific diagnosis of moderate and severe OIIRR compared to CG. Cytokines that showed significant changes in their expression are identified by *blue boxes* 

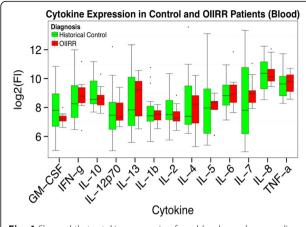

**Fig. 4** Showed that cytokine expression from blood samples according to RRG versus CG

blood factors among moderate and severe RRG (p > 0.05). However, subdividing the main groups by their gender further reduced sample numbers, and hence findings should be evaluated with caution.

### Discussion

This pilot study identified that cytokine expression between different diagnostic groups is more sensitive using saliva than in blood samples. In comparison to gingival crevicular fluid (GCF), saliva as a source to identify cytokines is considered remote from the root inflammatory zone, which means least overlapping of cytokines expressions [31, 32]. Thus, sampling saliva, as a chair-side screening test, is both affordable and easy compared to collecting blood or GCF. However, this study also showed that taking saliva samples might provide some indication of systemic reaction to potential inflammation.

The concept that pro-inflammatory cytokines are resorptive factors and anti-inflammatory cytokines are anti-resorptive factors is an oversimplified view and one that is changing. In our study, although the significant increase in IL-7 and a decrease in IL-4 could be linked specifically to root inflammatory phase, the increase in anti-inflammatory cytokines IL-10, IL-12p70 and IFN-y was also significant. The anti-inflammatory cytokines may be upregulated to stimulate a constant state of remodelling in the bone akin to the body's defence mechanism. Cytokines mediate bone damage by driving the differentiation and activation of the bone-resorbing cell, the osteoclast [33], as well as playing an essential role in immune cell development and immune-regulation. More recent evidence suggested that the effect of cytokine levels' alterations is not a singular effect, that is, cytokines that promote inflammation can also have anti-inflammatory and immunosuppressive actions [34]. O'Shea et al. suggested that the combination of cytokines exerts variable effects at different times during autoimmune disease processes. IFN- $\gamma$ , for example, has been shown to have multiple roles in autoimmunity; one as a mediator in autoimmune disease and another as having a protective role [34]. Thus, based on the findings of our study, it was difficult to precisely define the link between cytokines in OIIRR based on the small sample size.

A lack of significant difference in cytokine expression between genders is similar to the findings of Linge and Linge [3]. They noted that there was no connection between sex and severity of root resorption; therefore, if elevated levels of certain cytokines are linked to root resorption, gender may not play a role in affecting cytokine expression.

Osteocalcin and P1NP seemed to be the only blood factors that showed a significant difference between CG and RRG. However, gender appeared to have a more significant effect on osteocalcin and P1NP levels than diagnosis. It is important to isolate the effects of age and gender on blood osteocalcin and P1NP levels since bone turnover can be upregulated as a natural process of human growth. Previous research has shown that the distribution of osteocalcin at different sites of remodelling may be age- and gender-related changes [35]. Another study has revealed pubertal increases in P1NP level in both sexes [36]. Therefore, blood osteocalcin and P1NP may not be useful clinical markers to predict the susceptibility of patients to OIIRR as often these patients are receiving treatment at stages of natural growth and development.

This study applied computations to estimate radiographical magnification differences (RMD) between pre- and post-treatment OPGs taken by different operators and machinery [30]. Nevertheless, it was limited in its capacity to account for tilting of teeth especially maxillary and mandibular anterior teeth which are the most commonly affected teeth with extensive OIIRR [4, 37]. Another factor that should be considered in this study is the radiographical judgemental errors (RGE) in equating roots' length from the OPGs. RGE is the result of film-related factors and/or radiographical conspicuity. Film-related factors include variation in radiographical brightness and contrast between pre- and post-treatment radiographs [38]. While conspicuity is a radiographic term which describes the background 'noise' caused by adjacent anatomical structures causing difficulty in assessing the examination area [8, 38], conspicuity arose when root apices were outside the narrow focal trough [39], incompletely developed roots or when the cervical vertebrae and other anatomical structures obscured the root apices. To overcome RGE and IGE, digital subtraction radiography (DSR) is recommended in prospective researches. DSR is a technique that requires the subtraction of one radiographic image from another, provided these two images have identical and reproducible projections of the same anatomic region [8, 9, 38]. For reproducibility

purpose of DSR, bite registration with polyvinylsiloxane silicon impression material, invested into the bite block of a beam-guiding device, is used [8, 38]. After a series of radiographs are obtained at different time intervals, stable horizontal and vertical landmarks can be selected and eliminated in order to ensure measurement accuracy of the periapical regions between radiographs [38].

It is worth mentioning that many eligible participants deterred from consenting to participate in this pilot study and a repeated measurement of the saliva and blood sample were not undertaken to decrease the risk of bias. The main reason was that this study required large volumes of saliva and blood sample to be sent for laboratory testing. Recently, the use of microfluidic biosensors (MFB) as part of point-of-care diagnostic portable devices (PoC) was recommended in the monitoring of cytokine expression in a clinical setting [40]. The detection times of MFB are relatively faster than conventional laboratory testing, taking only from a few seconds to tens of seconds to process the sample. Another advantage of MFB is the small sample volume that could be used, ranging from micro-litres to nano-litres [41]. Prospect adoption of PoC devices in orthodontic practices could be used for accurate detection of cytokine expression and level changes. Thus, it would be possible to 'red-flag' patients that are more at risk of extensive OIIRR earlier. Subsequently, patients at risk can receive adequate modification in their orthodontic treatment, perhaps even pausing treatment which would allow the regenerative properties of cementum to repair the root surface, thereby minimising irreversible loss of root structure [6, 7].

Finally, as the relationship between cytokines and OIIRR in our study was based on the small sample size, future prospective studies with larger samples may yield interesting results, in particular the pre- and post-orthodontic level of cytokine.

### **Conclusions**

This study found that saliva might be more efficient in measuring changes in cytokine expression than blood. Osteocalcin and P1NP appeared to be the only blood factors that showed a significant difference between groups.

The weak association between treatment variables and patient characteristics with the degree of root resorption suggests that increased expression of pro-inflammatory, as well as anti-inflammatory cytokines, may be determinants in the development of moderate to severe OIIRR. However, the expression of cytokines may also be affected by any other potential inflammation in the body.

Further investigations could utilise digital subtraction radiography techniques and microfluidic biosensors, in a larger group of patients, to provide a more accurate and detailed insight into the mechanisms of OIIRR. Cytokine expression at different time intervals, during and after orthodontic treatment, may also give more information about the inflammatory nature of OIIRR.

### Acknowledgements

The authors would like to acknowledge the Australian Society of Orthodontics Foundation for Research and Education, the Australian Proteome Analysis Facility at Macquarie University, Dr. Terry Whittle, Dr. Edmond Breen, Mr. Alamgir Khan and Mr. Torren Carter for their great supports and assistances.

### Authors' contributions

DY: Participated in the design and coordination of the study, carried out the sample collection and made substantial contributions to analysis and interpretation of data. JC and RA: Participated in the design and coordination of the study, carried out the sample collection and measured the volume of OlIRR. AG: Performed the data analysis and performed the statistical analysis. OD: Conceived the study, participated in the design of the study and made substantial contributions to analysis and interpretation of data. MA: Made substantial contributions to interpretation of data and involved in revising the study critically. AD: Conceived the study, participated in the design and coordination of the study and made substantial contributions to analysis and interpretation of data. All authors drafted the manuscript, read and approved the final manuscript.

### Competing interests

The authors declare that they have no competing interests.

### **Publisher's Note**

Springer Nature remains neutral with regard to jurisdictional claims in published maps and institutional affiliations.

### Author details

<sup>1</sup> Discipline of Orthodontics, Faculty of Dentistry, University of Sydney, Sydney, Australia. <sup>2</sup> Australian Proteome Analysis Facility (APAF), Sydney, Australia. <sup>3</sup> John Radcliffe Hospital, Oxford University Hospitals NHS Foundation Trust, Oxford, UK. <sup>4</sup> Eastman Dental Hospital, University College London Hospitals NHS Foundation Trust, London, UK.

Received: 1 May 2017 Accepted: 6 June 2017 Published online: 18 September 2017

### References

- Asano M, Yamaguchi M, Nakajima R, Fujita S, Utsunomiya T, Yamamoto H, Kasai K. IL-8 and MCP-1 induced by excessive orthodontic force mediates odontoclastogenesis in periodontal tissues. Oral Dis. 2011;17:489–98.
- Brezniak N, Wasserstein A. Orthodontically induced inflammatory root resorption. Part I: the basic science aspects. Angle Orthod. 2002;72:175–9.
- Linge BO, Linge L. Apical root resorption in upper anterior teeth. Eur J Orthod. 1983;5:173–83.
- Levander E, Malmgren O. Evaluation of the risk of root resorption during orthodontic treatment: a study of upper incisors. Eur J Orthod. 1988;10:30–8.
- De Paula RS, Ortolan GO, Dos Santos LM, Tobouti PL, Hidalgo MM, Consolaro A, Itano EN. Anti-dentine antibodies with root resorption during orthodontic treatment. Eur J Orthod. 2011;33:583–91.
- Deane S, Jones AS, Petocz P, Darendeliler MA. Physical properties of root cementum: part 12. The incidence of physiologic root resorption on unerupted third molars and its comparison with orthodontically treated premolars: a microcomputed-tomography study. Am J Orthod Dentofac Orthop. 2009;136:148 e141–149. discussion 148-149.
- Weltman B, Vig KW, Fields HW, Shanker S, Kaizar EE. Root resorption associated with orthodontic tooth movement: a systematic review. Am J Orthod Dentofac Orthop. 2010;137:462–76. discussion 412A.
- Khojastehpour L, Khosropanah H, Kharazifard M. The effect of bite registration on the reproducibility of parallel periapical radiographs obtained with two month intervals. J Dent Tehran Uni Med Sci. 2006;3:87–91.
- Ono E, Medici Filho E, Faig Leite H, Tanaka JL, De Moraes ME, De Melo Castilho JC. Evaluation of simulated external root resorptions with digital radiography and digital subtraction radiography. Am J Orthod Dentofac Orthop. 2011;139:324–33.

- Hartsfield Jr J, Everett E, Al-Qawasmi R. Genetic factors in external apical root resorption and orthodontic treatment. Crit Rev Oral Biol Med. 2004;15:115–22.
- Tuncer BB, Özmeriç N, Tuncer C, Teoman İ, Çakilci B, Yücel A, Alpar R, Balos K. Levels of interleukin-8 during tooth movement. Angle Orthod. 2005;75: 631–6
- Ren Y, Hazemeijer H, de Haan B, Qu N, de Vos P. Cytokine profiles in crevicular fluid during orthodontic tooth movement of short and long durations. J Periodontol. 2007;78:453–8.
- 13. Hartsfield Jr J. Pathways in external apical root resorption associated with orthodontia. Orthod Craniofac Res. 2009;12:236–42.
- Kim N, Kadono Y, Takami M, et al. Osteoclast differentiation independent of the TRANCE-RANK-TRAF6 axis. J Exp Med. 2005;202:589–95.
- Ragab AA, Nalepka JL, Bi Y, Greenfield EM. Cytokines synergistically induce osteoclast differentiation: support by immortalized or normal calvarial cells. Am J Physiol Cell Physiol. 2002;283:C679–687.
- Toraldo G, Roggia C, Qian WP, Pacifici R, Weitzmann MN. IL-7 induces bone loss in vivo by induction of receptor activator of RANKL and TNFα from T cells. Proc Natl Acad Sci. 2003;100:125–30.
- Baumrind S, Korn EL, Boyd RL. Apical root resorption in orthodontically treated adults. Am J Orthod Dentofac Orthop. 1996;110:311–20.
- Moreno JL, Kaczmarek M, Keegan AD, et al. IL-4 suppresses osteoclast development and mature osteoclast function by a STAT6-dependent mechanism: irreversible inhibition of the differentiation program activated by RANKL. Blood. 2003;102:1078–86.
- Takayanagi H, Sato K, Takaoka A, Taniguchi T. Interplay between interferon and other cytokine systems in bone metabolism. Immunol Rev. 2005;208:181–93.
- Walsh MC, Kim N, Kadono Y, Rho J, Lee SY, Lorenzo J, Choi Y.
  Osteoimmunology: interplay between the immune system and bone metabolism. Annu Rev Immunol. 2006;24:33–63.
- Christainsen RL. Commetary: throxine administration and its effects on root resorption. Angle Orthod. 1994;64:399–400.
- Wiebkin O, Cardaci S, Heithersay G, Pierce A. Therapeutic delivery of calcitonin to inhibit external inflammatory root resorption. Dent Traumatol. 1996;12:265–71.
- Hashimoto F, Kobayashi Y, Mataki S, Kobayashi K, Kato Y, Sakai H.
  Administration of osteocalcin accelerates orthodontic tooth movement induced by a closed coil spring in rats. Eur J Orthod. 2001;23:535–45.
- Goldie RS, King GJ. Root resorption and tooth movement in orthodontically treated, calcium-deficient, and lactating rats. Am J Orthod. 1984;85:424–30.
- Brezniak N, Wasserstein A. Root resorption after orthodontic treatment: Part
  literature review. Am J Orthod Dentofac Orthop. 1993;103:138–46.
- Alhashimi N, Frithiof L, Brudvik P, Bakhiet M. Chemokines are upregulated during orthodontic tooth movement. J Interf Cytokine Res. 1999;19:1047–52.
- Remington DN, Joondeph DR, Årtun J, Riedel RA, Chapko MK. Long-term evaluation of root resorption occurring during orthodontic treatment. Am J Orthod Dentofac Orthoped. 1989;96:43–46.
- Collins MK, Sinclair PM. The local use of vitamin D to increase the rate of orthodontic tooth movement. Am J Orthod Dentofac Orthop. 1988;94:278–84.
- 29. Owmann-Moll P, Kurol J. Root resorption after orthodontic treatment in high-and low-risk patients: analysis of allergy as a possible predisposing factor. Eur J Orthod. 2000;22:657–63.
- Linge L, Linge BO. Patient characteristics and treatment variables associated with apical root resorption during orthodontic treatment. Am J Orthod Dentofac Orthop. 1991;99:35–43.
- 31. Zainal Ariffin SH, Yamamoto Z, Megat Abdul Wahab R, Zainal Ariffin Z. Cellular and molecular changes in orthodontic tooth movement. Sci World J. 2011:11:1788–803.
- 32. Perinetti G, Paolantonio M, D'Attilio M, D'Archivio D, Dolci M, Femminella B, Festa F, Spoto G. Aspartate aminotransferase activity in gingival crevicular fluid during orthodontic treatment. A controlled short-term longitudinal study. J Periodontol. 2003;74:145–52.
- 33. Schett G. Effects of inflammatory and anti-inflammatory cytokines on the bone. Eur J Clin Investig. 2011;41:1361–6.
- 34. O'Shea JJ, Ma A, Lipsky P. Cytokines and autoimmunity. Nat Rev Immunol. 2002:2:37–45
- Ingram RT, Park Y-K, Clarke BL, Fitzpatrick LA. Age-and gender-related changes in the distribution of osteocalcin in the extracellular matrix of normal male and female bone. Possible involvement of osteocalcin in bone remodeling. J Clin Invest. 1994;93:989.

- Ebeling PR, Peterson JM, Riggs BL. Utility of type I procollagen propeptide assays for assessing abnormalities in metabolic bone diseases. J Bone Miner Res. 1992;7:1243–50.
- Preoteasa CT, Ionescu E, Preoteasa E, Comes CA, Buzea MC, Gramescu A. Orthodontically induced root resorption correlated with morphological characteristics. Romanian J Morphol Embryol. 2009;50:257–62.
- Mikrogeorgis G, Lyroudia K, Molyvdas I, Nikolaidis N, Pitas I. Digital radiograph registration and subtraction: a useful tool for the evaluation of the progress of chronic apical periodontitis. J Endod. 2004;30:513–7.
- Lund H, Grondahl K, Hansen K, Grondahl HG. Apical root resorption during orthodontic treatment. A prospective study using cone beam CT. Angle Orthod. 2012;82:480–7.
- Kumar S, Kumar S, Ali M, Anand P, Agrawal W, John R, Maji S, Malhotra BD. Microfluidic-integrated biosensors: Prospects for point-of-care diagnostics. Biotechnol J. 2013;8:1267–79.
- 41. Wei F, Lillehoj PB, Ho C-M. DNA diagnostics: nanotechnology-enhanced electrochemical detection of nucleic acids. Pediatr Res. 2010;67:458–68.

# Submit your manuscript to a SpringerOpen<sup>®</sup> journal and benefit from:

- ► Convenient online submission
- ► Rigorous peer review
- ► Open access: articles freely available online
- ► High visibility within the field
- Retaining the copyright to your article

Submit your next manuscript at ▶ springeropen.com